



Supplementary Material

Effectiveness of *Commiphora wightii* Gel in Treatment of Alveolar Osteitis

Talaya Zahid¹, Nadia Naseem² and Sarah Ghafoor^{1*}

¹Department of Oral Biology, University of Health Sciences, Khayaban-e-Jamia, Punjab, Lahore

²Department of Morbid Anatomy and Histopathology, University of Health Sciences, Khayaban-e-Jamia, Punjab, Lahore



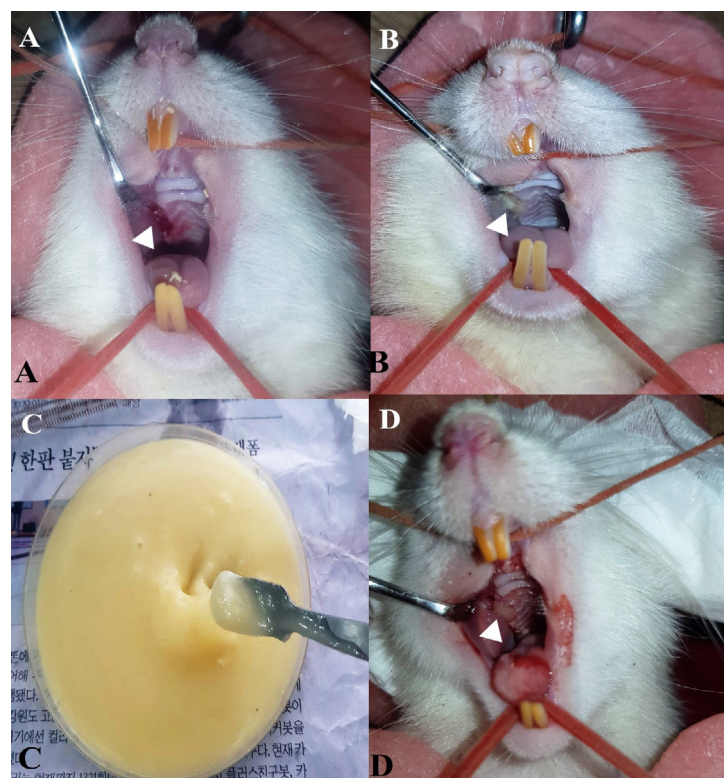

Supplementary Fig. 1. A, extraction of maxillary 1 molar tooth in C 1 without any infection or intervention showing normal healing of the extraction socket (arrowhead). B, group A 1 showing necrotic area of tooth extraction site (arrowhead) indicating presence of alveolar osteitis. C, Final prepared *Commiphora wightii* based mucoadhesive gel. D, Application of the mucoadhesive gel in group B 1 on the third day following the creation of alveolar osteitis model.

* Corresponding author: sarahghafoor@uhs.edu.pk
0030-9923/2026/0003-1137 \$ 9.00/0



Copyright 2026 by the authors. Licensee Zoological Society of Pakistan.

This article is an open access article distributed under the terms and conditions of the Creative Commons Attribution (CC BY) license (<https://creativecommons.org/licenses/by/4.0/>).