

Research Article



Potential Pathological Effects After Repeated Exposure to Tetrodotoxin in Reproductive System of Albino Male Rats

TAGHREED JABBAR HUMADAI*, BUSHRA IBRAHIM AL-KAISEI

Department of Pathology and Poultry Diseases, College of Veterinary Medicine, University of Baghdad, Baghdad, Iraq.

Abstract | The high light of this study was tetrodotoxin has a harmful toxic effect on rats that reflected on oxidative stress and increase IL1 and TNF alpha expression also induce hypospermatogenesis in testes and sperm stasis in epididymis. So, the objective of the present study was to evaluate the toxic effect of tetrodotoxin on the histological structure of male reproductive system and oxidative stress induction in male albino rats. The methods included sixty male albino rats at age 8-9 weeks and weighted 190-200 gm were divided into three groups: The first group: Consisted of 20 rats control were given distilled water and normal rat pellet, the second group: Consisted of 20 rats injected weekly 0.5µg /kg. b.w. by I/P route which represented 1/20 LD₅₀ of tetrodotoxin, the third group: It also consisted of 20 rats injected weekly 1 µg /kg. b.w. by I/P route which represented 1/10 LD₅₀ of tetrodotoxin. At the end of experiment (90 days) all animals were scarified for study the biochemical, histopathological investigations and Immunohistochemistry study. The results of this study showed oxidative stress elevation in Malon Di-Aldehyde concentration in testes, epididymis tissue treated with tetrodotoxin. The pathological lesion in testes of animals exposed to toxic dose of tetrodotoxin was characterized by obvious disruption of seminiferous tubules with absence of leydig cells and congestion, in epididymis tissue the most histopathological section showed widening of intertubular distance with evidence of sperm stasis, focal hyperplasia of epididymal lining with blood vessels congestion and sever mononuclear cells infiltration in the vascular connective tissue, fibrovascular tissue with newly form capillaries between epididymal tubules. The Immunohistochemistry study revealed an increase in the scoring of interleukin1 (IL1) expression in testes and epididymis that showed the highest score (3), whereas the tumor necrosis factor alpha (TNF α) expression showed highest score (4) in the testes and epididymis tissue. The conclusion of the recent investigation found that tetrodotoxin has a harmful toxic effect on rats that indicated the effects of oxidative stress and increase interleukin1 (IL 1) and tumor necrosis factor alpha (TNF α) expression also induce hypospermatogenesis in testes and sperm stasis in epididymis.

Keywords | Tetrodotoxin, Testes, Epididymis, Pathological changes, Malon Di-Aldehyde, Interleukin 1, Tumor necrosis factor alpha

Received | December 15, 2023; **Accepted** | January 01, 2024; **Published** | February 26, 2024

***Correspondence** | Taghreed Jabbar Humadai, Department of Pathology and Poultry Diseases, College of Veterinary Medicine, University of Baghdad, Baghdad, Iraq; **Email:** tagreed.j@covm.uobaghdad.edu.iq

Citation | Saad AS, Ali THA, Alatteehy N, Elmasry D (2024). Potential pathological effects after repeated exposure to tetrodotoxin in reproductive system of albino male rats. Adv. Anim. Vet. Sci. 12(4): 732-741.

DOI | <https://dx.doi.org/10.17582/journal.aavs/2024/12.2.732.741>

ISSN (Online) | 2307-8316



Copyright: 2024 by the authors. Licensee ResearchersLinks Ltd, England, UK.

This article is an open access article distributed under the terms and conditions of the Creative Commons Attribution (CC BY) license (<https://creativecommons.org/licenses/by/4.0/>).

INTRODUCTION

A wide range of creatures, including pufferfish, blue-ringed octopuses, several crabs, and numerous amphibians, contain tetrodotoxin (TTX). A strong neurotoxin

known as TTX was initially discovered in a few Tetraodontidae pufferfish species. It is unbound by proteins, low molecular weight, tasteless, odorless, and heat-stable (Hassoun *et al.*, 2022). Fast voltage-gated sodium channels are blocked by tetrodotoxin, which results in toxicity and clin-

ical symptoms related to the heart, brain, and gastrointestinal systems (Zimmer, 2010). Time and dose depend on when tetrodotoxin toxicity first manifests and how severe it gets. Clinical signs and symptoms might vary from uncertain, mild complaints to respiratory failure, paralysis of the muscles, and even death (Alhatali *et al.*, 2022). At much lower dosages, tetrodotoxin exhibits therapeutic benefits; it is presently primarily used to treat visceral, neuropathic, and/or cancer-related pain. (Bucciarelli *et al.*, 2021).

Vinagre *et al.* (2003) and Pinho *et al.* (2005), Al-Sabaawy and Al-Kaisie (2021) found that some toxins produce oxidative stress and disrupt crustacean osmotic and ionic processes. The toxins of *lagocephalus lagocephalus* (tetrodotoxin) are well documented to have a range of effects on organism cells. Saoudi *et al.* (2011) examined *lagocephalus lagocephalus* meat and liver extracts' hepato- and nephrotoxic effects on rats. Using raw or cooked *lagocephalus lagocephalus* extracts can lower serum level of transaminases (Aspartate Aminotransferase, Alanine transaminase) Alkaline Phosphatase, Lactic Dehydrogenase, and Gamma Glutamyl Transferase enzyme and increase of these enzyme in liver (Saoudi *et al.*, 2011). Long-term toxin delivery causes the mitochondrial and monooxygenase systems to malfunction, which can lead to changes in these systems including an increase in reactive oxygen species (ROS) production (Ito *et al.*, 2000). Oxidative stress and cell damage may result from increased reactive oxygen species (ROS) generation that exceeds antioxidant defense and repair capabilities (Zegura *et al.*, 2003, Abd and Gathwan, 2022). According to Özogul and Hamed (2018), anatoxin and tetrodotoxin are both Mar-ian toxins with similar clinical symptoms, which means that the histopathological alterations caused by anatoxin are the same as those caused by tetrodotoxin. In the testes of mice, anatoxin caused dose-dependent histopathological changes that included seminiferous tubule degenerations, spermatogenic cell line intercellular disassociation, germ cell sloughing into the tubular lumen, vacuolization in Sertoli cells, and germ cell loss (Yavasoglu *et al.*, 2008). Additionally, in all treatment groups, there was a significant decrease in the epithelial thickness of seminiferous tubules in a dose-dependent manner. According to He *et al.*'s investigation from 2022, exogenous tetrodotoxin (TTX) administration mostly caused feminization of the testis gene expression pattern, upregulation of additional metabolic pathways, and an increase in apoptosis in *Takifugu rubripes*. More evidence supporting the negative effects of high tetrodotoxin on testicular development. According to Yavasoglu *et al.* (2008), anatoxin (marange toxin) significantly reduces cauda epididymis weights in treated groups compared to controls. All treatment groups showed dose-dependent decreases in cauda epididymis sperm relative to controls. Therefore, the current work's emphasis was on histopathological, immunohistochemical changes and

biochemical effects recorded in testes and epididymis of male rats injected intraperitoneally with tetrodotoxin.

MATERIALS AND METHODS

CHEMICALS

Tetrodotoxin (Purity: >=98%, Formula: $C_{11}H_{17}N_3O_8$, Molecular Weight: 319.27) obtained from Wuhan ChemFaces Biochemical CO., Ltd. Company, china, Store in a well closed container. Protected from air and light, refrigerate or freeze. (2-8°C). Distilled water was used to dissolve and dilute tetrodotoxin to the needed amounts.

EXPERIMENTAL ANIMALS

Sixty mature white male albino rats weight between 190 and 200 grams and (8-9) weeks age were used in this investigation. They were procured for adaptation from the veterinary and Medical College's animal facility at Baghdad University. The animals were housed in plastic cages within a room that was equipped with air conditioning and maintained at a temperature of 25 ± 2 degrees Celsius at all times. The bedding in the plastic cages was made of hard-wood chips, and it was changed on a regular basis to maintain a clean environment. Ad libitum water and food pellets were provided to the rats. The University of Baghdad's College of Veterinary Medicine's local committee for animal care and use has approved the use of animals (number 2284/P. G at 18/10/2023) in compliance with ethical norms.

EXPERIMENTAL DESIGN

Sixty mature white male albino rats used in this experiment were separated into three groups according to (Humadai and AL-Kaisei, 2023 under press) each group consisted of twenty animals as follows: 1st group: control group contains (20) rats were given distilled water and normal pellet for 90 days, 2nd group: contains (20) rats were given (0.5 µg/kg.bw) weekly I/P injection by Disposable sterile syringes (1 ml) for 90 days, 3rd group: conations (20) rats were given (1µg/kg.bw) weekly I/P injection by Disposable sterile syringes (1 ml) for 90 days. After 90 days, animals from each group were sacrificed for study the biochemical, histopathological investigations and immunohistochemistry study.

PARAMETERS OF EXPERIMENT

BIOCHEMICAL ANALYSIS (DETERMINATION OF TISSUE MALON DI-ALDEHYDE ASSAY (MDA) BY ELISA TECHNIQUE

ELISA Kit purchased from China's ELK Biotechnology used to measure the amount of malon Di-aldehyde in male rats' testicles and epididymis tissue as pictograms per milliliter (Pg/mL), and this test was carried out in accordance with the manufacturer's procedure.

PATHOLOGICAL ANALYSIS

Animals were chloroform-anesthetized and then scarified at the conclusion of the trial, which lasted 90 days. The specimens (testes, epididymis) were collected and preserved for fixation in a 10% neutral buffered formalin and processed them normally using a histokinete after that Paraffin blocks with implanted tissue slices were sectioned by microtome and staining by Hematoxylin and eosin stain then investigated in light microscope (Suzuki *et al.*, 2014).

IMMUNOHISTOCHEMISTRY ASSAYS

The immunohistochemistry was performed using Dako EnVision detection immunohistochemistry kit (Envision FLEX, Dako, K8000, Denmark), Anti-IL-1 primary antibody (E-AB-40407, Elabscience, China) and anti-TNF α primary antibody (E-AB-40015, Elabscience, China) were used for detection interleukin1 (IL-1) and tumor necrosis factor alpha (TNF α) in testes and epididymis tissue in current study and this assay was carried out in accordance with the manufacturer's procedure.

SCORING

In each region, a minimum of 10 randomly selected high-power fields were utilized to determine the quantity of positive cells present in the tissue samples dyed with dye. Additionally, the quantity of positive cells in the fields was determined. The immune-stained sections were scrutinized by two observers using a light microscope equipped with a 400X objective lens. To assess the number of immune cells in the liver, brain, testis, and epididymis specimens, a count of one thousand cells was performed on each section. The scores listed below were utilized to calculate the quantitative evaluation of compound expression, according to Zenclussen *et al.* (2003): zero (one to ten), one (fifteen to thirty), two (thirty-one to fifty), three (fifty-one to one hundred) and four (one hundred twenty to two hundred) and more positive cells).

STATISTICAL ANALYSIS

Statistical analysis was done using SAS 9.1 (SAS, 2010). A one-way analysis of variance (ANOVA) and a post hoc test using the least significant differences (LSD) were used to determine the significance of mean differences; statistical significance is reached when $P < 0.05$.

RESULTS AND DISCUSSION

TISSUE MALON DI-ALDEHYDE (MDA) ASSAY

The results of Malon Di-Aldehyde in the tissue treated with tetrodotoxin for 90 day showed significant increase ($P < 0.05$) in their concentration in testis and epididymis (40.74 ± 0.27 , 31.30 ± 0.18) respectively at dose $0.5 \mu\text{g/kg.bw}$, while at dose $1 \mu\text{g/kg.bw}$ reached to (52.30 ± 0.27 , 46.69 ± 0.19), respectively, compared with control group

(1075.51 ± 0.23 , 51.07 ± 0.21 , 31.25 ± 0.19 , 16.06 ± 0.18), the result was shown in Table (1).

Table 1: The effect of Tetrodotoxin on (Malon Di aldehyde assay) MDA (pg/ ml) in testes and epididymis tissue of rat for chronic toxicity.

Organ/Group	Testis	Epididymis
Control	$31.25 \pm 0.19c$	$16.06 \pm 0.18c$
$0.5 \mu\text{g/kg.bw}$	$40.74 \pm 0.27b$	$31.30 \pm 0.18b$
$1 \mu\text{g/kg.bw}$	$52.30 \pm 0.27a$	$46.69 \pm 0.19a$
LSD	0.74	0.55

*Means with a different letter in the same column are significantly different ($P < 0.05$)

CLINICAL SIGNS AND SYMPTOMS:

In experimental animals, the effects that are observed upon acute exposure include skeletal muscle fasciculation, apathy, lethargy, ataxia, ascending progressive paralysis and death.

HISTOPATHOLOGICAL STUDY

First Group (Control)

No changes observed in the histopathological section of this group

Second Group (0.5 Mg /Kg. B.w.)

The main histopathological changes of rat testes showed sever degenerated changes of spermatogonia cells with irregular appearance of spermatid and presence of edematous substance between degenerated seminiferous tubules. In other section obvious disruption of seminiferous tubules with necrotic finding of some tubules with absence of leydig cells and evidence of hypospermatogenesis. Also intertubular edema with mild mononuclear cells infiltration and necrotic of immature spermatid with obvious subcapsular vascular congestion and dilation. The histopathological section of rat epididymis showed irregularity of epididymal tubules with obvious atrophy of some tubules (Fig. 1).

Third Group (1 Mg /Kg. B.w.)

The main histopathological section showed obvious disruption of seminiferous tubules with absence of leydig cells with central clamping of necrotic spermatogonia. Also there is sever degenerative changes of spermatogonia cells with irregular appearance of spermatid and presence of edematous substance between degenerated seminiferous tubules. Marked reduction of spermatogonia cells lining with sperm irregularity. In other section there is disorganized irregular seminiferous tubules with subscapular dilation and congestion. Also clumping of degenerated spermatocyte with necrotic sperms and obvious widening of interlobular septa. The histopathological section of rat epididymis showed Focal hyperplasia of epididymal lin-

ing with blood vessels congestion and sever mononuclear cells infiltration in the vascular connective tissue. In other section there is moderate widening of some epididymal tubules with giant tubules appearance and slight degeneration of mature sperms. Fibrovascular tissue and newly form capillaries between epididymal tubules with evidence of sperms stasis. (Fig. 2)

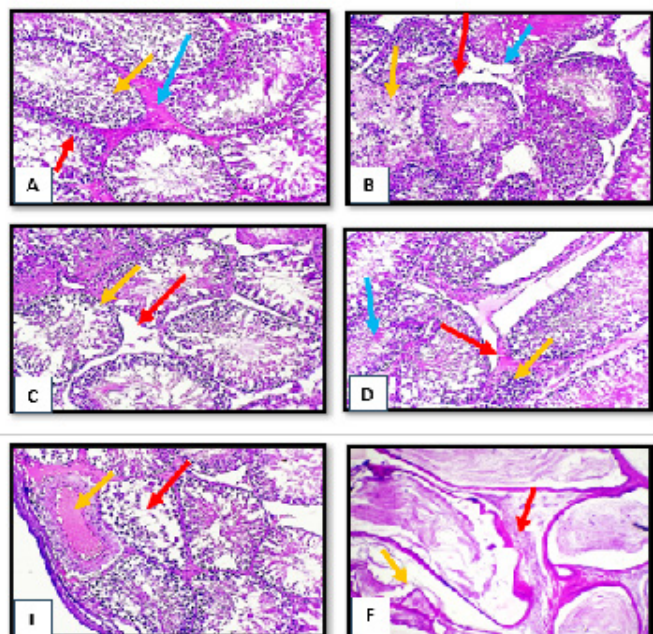

Figure 1: Histopathological section of testes and epididymis tissue from tetrodotoxin treated group (0.5 µg/kg.bw) of male albino rats (A) sever degenerated changes of spermatogonia cells (red arrow) with irregular appearance of spermatid (yellow arrow) with presence of edematous substance between degenerated seminiferous tubules. (B) obvious disruption of seminiferous tubules (red arrow) with necrotic finding of some tubules (yellow arrow) with absence of leydig cells (blue arrow). (C) complete loss of leydig cells (red arrow) with evidence of hypospermatogenesis (yellow arrow). (D) intertubler edema (red arrow) with mild mononuclear cells infiltration (yellow arrow) with necrotic of immature spermatid (blue arrow). complete necrosis of spermatogonial cells (red arrow) with obvious subcapsular vascular congestion and dilation (yellow arrow). (E) complete necrosis of spermatogonial cells (red arrow) with obvious subcapsular vascular congestion and dilation (yellow arrow). H&E, x10. (F) marked irregularity of epididymal tubules (red arrow) with obvious atrophy of some tubules (yellow arrow). H&E, x40

IMMUNOHISTOCHEMISTRY STUDY

Interleukin1 (Il1) Expression

The results of IL1 expression in the tissue treated with tetrodotoxin for 90 day showed significant elevation ($P < 0.05$) in their score in testes and epididymis (42.67 ± 0.33 , 47.33 ± 0.33) respectively at dose $0.5 \mu\text{g/kg.bw}$, while at

dose $1 \mu\text{g/kg.bw}$ reached to (99.00 ± 0.57 , 97.33 ± 0.33) respectively compared with control group (0.00 ± 0.00), the result was shown in Table 2.

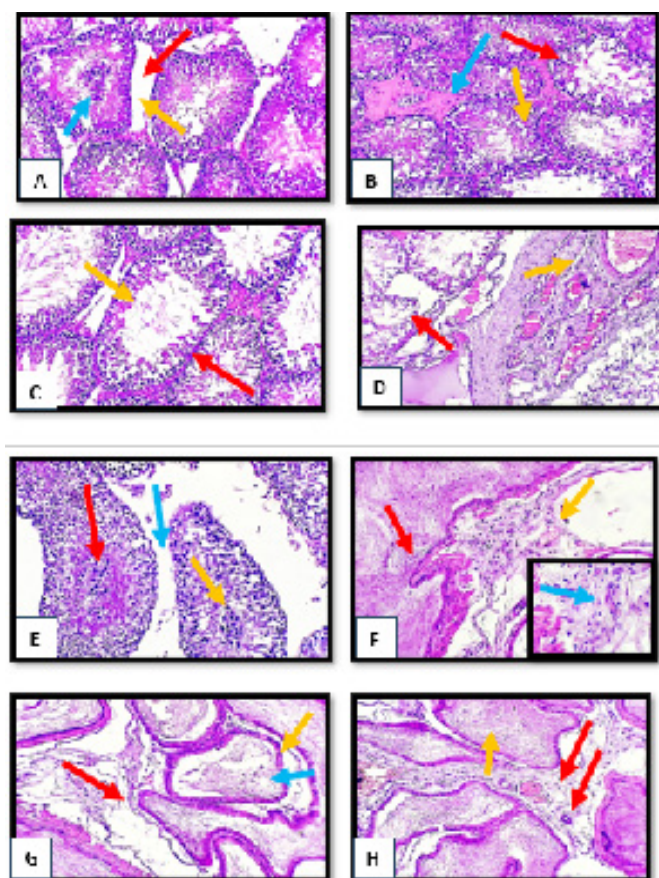

Figure2: Histopathological section of testes and epididymis tissue from tetrodotoxin treated group ($1 \mu\text{g/kg.bw}$) of male albino rats (A) disruption of seminiferous tubules (red arrow) with absence of leydig cells (yellow arrow) with central clamping of necrotic spermatogonia (blue arrow). (B) sever degenerative changes of spermatogonia cells (red arrow) with irregular appearance of spermatid (yellow arrow) with presence of edematous substance between degenerated seminiferous tubules (blue arrow). (C) marked reduction of spermatogonia cells lining (red arrow) with sperm irregularity (yellow arrow). (D) disorganized irregular seminiferous tubules (red arrow) with subcapsular dilation and congestion (yellow arrow). (E) clumping of degenerated spermatocyte (red arrow) with necrotic sperms (yellow arrow) with obvious widening of interlobular septa (blue arrow). (F) focal hyperplasia of epididymal lining (red arrow) with blood vessels congestion (yellow arrow) with sever mononuclear cells infiltration in the vascular connective tissue (blue arrow) (H&E stain, X10, inset X40). (G) moderate widening of some epididymal tubules (red arrow) with giant tubules appearance (yellow arrow) with slight degeneration of mature sperms (blue arrow) (H&E stain, X10, inset X40). (I) fibrovascular tissue with newly form capillaries between epididymal tubules (red arrow) with sperms stasis (yellow arrow). (H&E stain, X10).

Table 2: The effect of tetrodotoxin on scoring for interleukin1 (IL1) expression in rat tissues for chronic toxicity.

Group/Organ	Testis	Score	Epididymis	Score
1 st group (Control)	0.00± 0.00c	0	0.00± 0.00c	0
2 nd group (0.5µg/kg.bw)(1/20)	42.67± 0.33b	2	47.33± 0.33b	2
3 rd group (1µg/kg.bw)(1/10)	99.00± 0.57a	3	97.33± 0.33a	3
LSD	1.33		0.94	

*Means with a different letter in the same column are significantly different(P<0.05)

Imunohistochemical Sections For Interleukin1 (IL 1) Detection

The result of Immunohistochemistry section of testis tissue for treated group showed moderate immune positive cells for interleukin 1 (IL1) antibody mainly in sertoli cells and spermatogonia and in interstitial leydig cells mostly in 3rd group. result of Immunohistochemistry section of epididymis tissue in treated group showed numerous immune positive cells for interleukin 1 (IL1) antibody in the epididymal epithelial cells lining mostly in 3rd group (Fig. 3).

Tumor Necrosis Factor Alpha (TNF alpha) Expression

The results of tumor necrosis factor alpha (TNF α) expression in the tissue treated with tetrodotoxin for 90 day showed significant elevation (P< 0.05) in their score in testes and epididymis (75.67±0.33, 78.67±0.33) respectively at dose 0.5µg/kg.bw, while at dose 1µg/kg.bw reached to (113.67±0.33, 119.67±0.33), respectively, compared with control group (0.00±0.00), the result was shown in Table 3.

Table 3: The effect of tetrodotoxin on scoring for tumor necrosis factor alpha (TNF alpha) expression in rat tissues for chronic toxicity.

Group/Organ	Testis	Score	Epididymis	Score
1 st group (Control)	0.00± 0.00c	0	0.00± 0.00c	0
2 nd group (0.2µg/kg.bw)(1/20)	75.67± 0.33b	3	78.67± 0.33b	3
3 rd group (1µg/kg.bw)(1/10)	113.67± 0.33a	4	119.67± 0.33a	4
LSD	0.94		0.94	

*Means with a different letter in the same column are significantly different (P<0.05).

Imunohistochemical Sections For Tumor Necrosis Factor Alpha (TNFα) Detection

The result of Immunohistochemistry section of testes tis-

sue showed numerous immune positive cells for TNFα antibody in sertoli cells and spermatogonia. The result of Immunohistochemistry section of epididymis tissue showed numerous and moderate immune positive cells for TNFα antibody in the epididymal epithelial cells lining (Fig. 4).

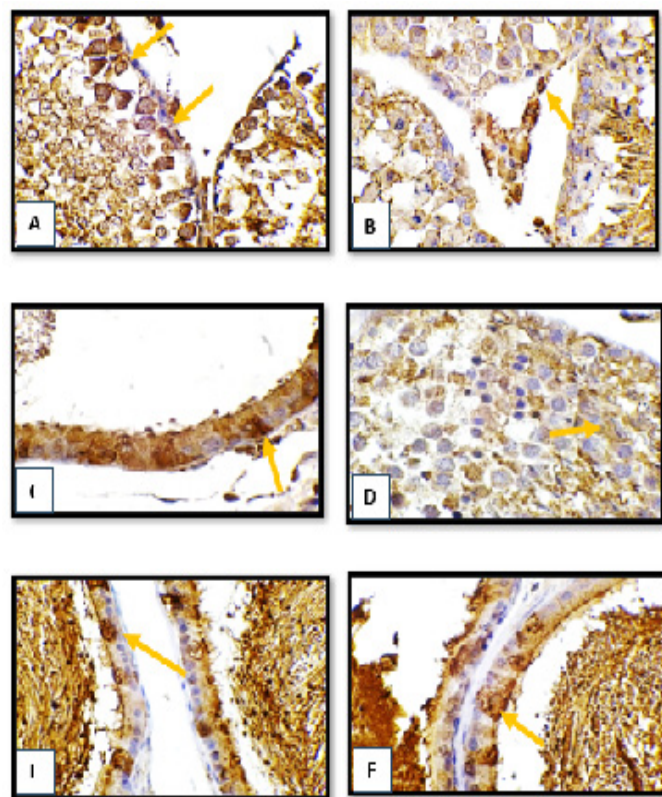

Figure 3: Immunohistochemistry section of testes and epididymis tissue from tetrodotoxin treated group (A,B,C) (0.5µg/kg.bw),(D,E,F) (1µg/kg.bw) of male albino rats (A),(B) moderate immune positive cells for IL 1 antibody (arrow)mainly in sertoli cells and spermatogonia.(C) numerous immune positive cells for IL 1 antibody (arrow) in the epididymal epithelial cells lining.(D) numerous immune positive cells for IL 1 antibody (arrow) in spermatocyte. (E) moderate immune positive cells for IL1 antibody (arrow) in epididymal epithelial cells lining.(F) numerous immune positive cells for IL 1 antibody (arrow) in epididymal epithelial cells lining. (DAB- chromogen, X40).

DISCUSSION

Lipid peroxidation of polyunsaturated fatty acids produces malon Di-aldehyde. The amount of malon Di-aldehyde in tissues can be used to evaluate the degree of lipid peroxidation (Laura *et al.*, 2003). Malon Di-aldehyde is produce when polyunsaturated lipids are broken down by reactive oxygen species. The synthesis of this molecule, a reactive aldehyde, employed as a biomarker to estimate an organism's level of oxidative stress because it is one of the several reactive electrophile species that induce toxic stress in

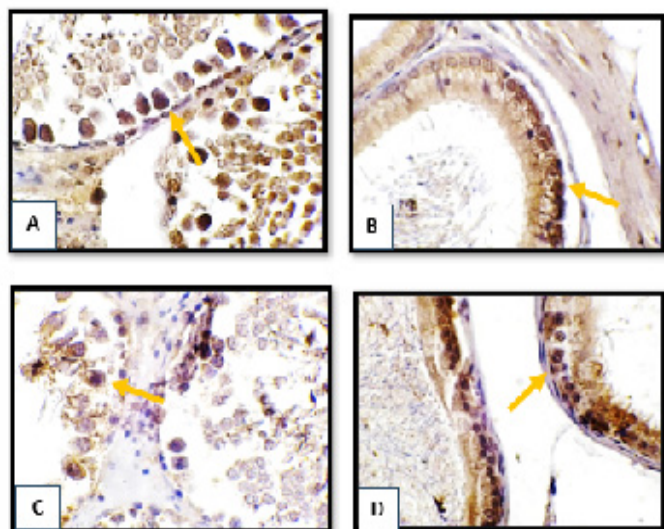

Figure 4: Immunohistochemistry section of testes and epididymis tissue from tetrodotoxin treated group (A, B) (0.5µg/kg.bw), (C, D) (1µg/kg.bw) of male albino rats (A) numerous immune positive cells for TNFα antibody (arrow) in sertoli cells and spermatogonia. (B) moderate immune positive cells for TNFα antibody (arrow) epididymal epithelial cells lining. (C) mild immune positive cells for TNFα antibody (arrow) mainly in spermatogonia. (D) numerous immune positive cells for TNFα antibody (arrow) in epididymal epithelial cells lining. (DAB-chromogen, X40).

cells (Fabisiak *et al.*, 2002 and Kang, 2006). The findings of the chronic toxicity exposure of malon Di-aldehyde in animal tissues were not consistent, with the testes and epididymis exhibiting significantly higher concentrations ($P < 0.05$) throughout every experimentation period and for both doses. This might be because tetrodotoxin incite the production of lipid peroxides, reactive oxygen species (ROS), DNA damage, and antioxidant enzyme activity in hepatocytes through the action of multispecific bile acid transporters (Gehringer *et al.*, 2004). Moreover, as indicated by the increased levels of thiobarbituric acid reactive substances (TBARS), this raises the body's oxidative stress. This is also associated with decreased levels of the scavenging enzymes in the liver, kidney, and spleen, including catalase, glutathione peroxidase activity (GPx), and superoxide dismutases (SOD) (Ding *et al.*, 1998, Neama and Yousif, 2022). Furthermore, due to the testicular tissue's extremely rapid rate of cell division, mitochondrial oxygen consumption, and relatively greater quantities of unsaturated fatty acids than in other tissues, oxidative stress plays a significant role in the development of male infertility (Asadi *et al.*, 2017). Oxidative stress caused by free radicals has a major role in sperm production and growth, sperm count reduction, sperm DNA fragmentation, and aberrant sperm production. Infertility is the result of these changes in sperm DNA alterations (Saleh and Agarwa, 2002). Li-

pid peroxidation is inducing in spermatozoa by increased reactive oxygen species (ROS) generation, and this has two significant effects: 1) Diminishing the sperm-oocyte combination; 2) rising the spermatozoa's capacity to adhere to the transparent region (zona placida) (Said and Agarwa, 2005). Additionally, oxidative stress damaged sperm DNA, which is why it's critical to preserve the accuracy and integrity of the DNA in the sperm nucleus in order to transfer genetic material entirely from one generation to the next. This is because genetic material disorders result in faulty genetic information being transmitted to the embryo. DNA deterioration increases under oxidative stress (Bennetts and Aitken, 2005, AL-Okaily and Nowfel, 2015). According to Wu *et al.* (2020), oxidative stress induced long-term alterations in the growing spermatozoa and epididymis that degrade the quality of sperm. In humans and other mammals, epididymal maturation is an essential stage in the development of viable and healthy spermatozoa (Robaire *et al.*, 2006). Following spermatogenesis, immature, immotile, completely formed spermatozoa enter the epididymis. As they exit, they develop the ability to move and physical characteristics that maximize their capacity for fertilization (Robaire *et al.*, 2006). Along with sperm maturation, the epididymis supplies spermatozoa with vital proteins through epididymosomes to preserve their biological functions and shield them from possible harm including oxidative stress-dependent injuries (Sullivan *et al.*, 2007).

The microscopic finding of chronic toxicity in the current study showed severe pathological changes in many organs and the severity of the lesions was dose dependent. The supporting guide derived from our histopathological changes of testes and epididymis in both tetrodotoxin concentrated groups showed different pathological lesions due to tetrodotoxin toxicity but these changes were more intensive in 3rd groups. Testes and epididymis in both group showed degenerated changes of spermatogonia cells, irregular appearance of spermatid, presence of edematous substance between degenerated seminiferous tubules, necrosis of some tubules, absence of leydig cells, central clamping of necrotic spermatogonia, mononuclear cells infiltration, reduction of spermatogonia cells lining with sperm irregularity, evidence of hypospermatogenesis, irregularity and atrophy of some epididymal tubules, sperm stasis, hyperplasia of epididymal lining, severe mononuclear cells infiltration. These results indicate that tetrodotoxin is responsible for increasing oxidative stress which induces alteration in plasma membrane by increasing lipid peroxidation and causes inhibition of sperm viability due to testicular and epididymal dysfunction (Asadi *et al.*, 2017). As well, the sperm is produced by the testes and requires further processing in the epididymis to mature and acquire the ability to fertilize (Xie *et al.*, 2016). The epididymis is an important organ

for maturing of sperm and gain their capability to fertilize (Han *et al.*, 2019). These findings are consistent with those of Yavasoglu *et al.* (2008), who found that anatoxin-a (Marian toxin)-treated mice had lower sperm counts in their cauda epididymis across all treatment groups as compared to control animals. Tetrodotoxin also reduced sperm motility and density. In mouse testes, anatoxin-a induces histopathological alterations that include degenerations of seminiferous tubules, spermatogenic cell line intercellular disassociation, sloughing of germ cells into tubular lumen, vacuolization in Sertoli cells, and loss of germ cells. The epithelial thickness of seminiferous tubules significantly decreased in all treatment groups.

The current results of immunohistochemically study showed increased in interleukin 1 (IL1) expression in the different rat organs that treated chronically with tetrodotoxin, the highest score was in the testes and epididymis (3) specially at 3rd group. This results are due to the tetrodotoxin toxicity that causes injury in these organs so many proinflammatory cytokines will be release to the circulation like Interleukin 1. (IL1) is a potent proinflammatory cytokine capable of triggering multiple physiological processes such as activation of lymphocytes, induction of acute-phase hepatic proteins, infiltration of leukocytes at sites of infection, fever and anorexia (Dinarello, 2006, Dinarello, 2009, Al-Ghurabi, 2013), clearly indicating that this cytokine is critical for innate immune response (AL-Samarrae and AL -Maadhidi, 2018). Interleukin 1 (IL1) mainly produced by macrophages during defensive reactions (Boraschi, 2022). The term interleukin 1(IL-1) refers to two cytokines, interleukin 1 alpha (IL-1 α) and interleukin 1 beta (IL-1 β) (Kaneko *et al.*, 2019). interleukin 1 alpha (IL-1 α) released from necrotic cells is considered a major inducer of sterile inflammation in several ischemic conditions, by inducing neutrophil and macrophage recruitment and interleukin 1 beta (IL-1 β) expression and maturation (Dinarello, 2012; Bertheloot and Latz, 2017). Additionally, it has been observed that testicular macrophages, postmeiotic germ cells, and Sertoli cells all produce interleukin 1 alpha (IL-1 α). Testicular macrophages, Sertoli cells, Leydig cells, and germ cells have all been found to carry interleukin 1 IL-1 receptors, indicating both autocrine and paracrine activities. Although this proinflammatory cytokine plays a significant role in maintaining normal testicular homeostasis, increased expression of it can cause dysfunctions in the testicles by tipping the scales in favor of inflammatory and immune responses. Once immune cells such as neutrophils and lymphocytes are either drawn to the testis or activated there such as by macrophages, germ cell apoptosis is seen, and spermatogenesis is interrupted (Lysiak, 2004).

The results of immunohistochemistry in the current study

showed increase in tumor necrosis factor alpha (TNF α) expression in organ of rat treated with tetrodotoxin chronically the highest score was in the testes and epididymis (4) this result is due to the toxicity of tetrodotoxin that causes injury and inflammation in these treated organ which lead to various proinflammatory cytokines released to the bloodstreams such as tumor necrosis factor alpha (TNF α). tumor necrosis factor alpha (TNF α) is a cytokine that affects different kinds of cells in pleiotropic ways. It is known to play a role in the etiology of some inflammatory and autoimmune disorders and has been identified as a key regulator of inflammatory responses (Bradley, 2008, Yar *et al.*, 2012). It is primarily produced by T lymphocytes, natural killer cells, activated macrophages (including alveolar macrophages, microglia, Langerhans cells, Kupffer cells, and astrocytes) and T lymphocytes (Horiuchi *et al.*, 2010). It is functionally known to initiate a cascade of other inflammatory chemicals, such as chemokines and additional cytokines. On the other hand, excessive or improper tumor necrosis factor alpha (TNF α) signaling activation is linked to chronic inflammation and may eventually cause the emergence of clinical consequences including autoimmune disorders (Jang *et al.*, 2021). TNF- α is a crucial cytokine that can cause inflammation and apoptosis, and it is essential in the disturbance of macrovascular and microvascular circulation both in vivo and in vitro (Yamagishi, 2009; Zhang, 2009). (Yang and Shao, 2016). Increased synthesis of TNF- α occurs when ROS are present, and tumor necrosis factor alpha (TNF- α) signaling exacerbates oxidative stress (Zhang, 2009). According to Zelová and Hošek (2013), there is a correlation between altered coagulation propensity and tumor necrosis factor alpha overexpression. tumor necrosis factor alpha, in brief, contributes to leukocyte adherence to the epithelium via expressing adhesion molecules causing vasodilatation and edema development. Moreover, it controls blood coagulation, increases oxidative stress at inflammatory sites, and indirectly raises body temperature (Zelová and Hošek, 2013). According to Yang and Seki (2015), tumor necrosis factor alpha (TNF α) induces apoptosis, proliferation, and inflammation. Testicular macrophages, pachytene spermatocytes, and round spermatids all release tumor necrosis factor alpha (TNF α) in the testes. Numerous studies indicate that tumor necrosis factor alpha (TNF α) in the normal testis functions through a paracrine pathway, and tumor necrosis factor receptors have been identified on Sertoli and Leydig cells. Under normal physiological settings, the testis produces tumor necrosis factor alpha (TNF α), which is crucial for preserving testicular function. Nonetheless, in some pathological situations, such as testicular torsion, testicular inflammation, and immunological response including the stimulation of immune cells (lymphocytes, neutrophils, macrophages) to testes, there is a rise in the expression of this cytokine. Testes with spermatogenesis disruption also

CONCLUSION AND RECOMMENDATION

On the basis of the current study's experimental results, we showed that tetrodotoxin has a harmful toxic effect on rats that indicated the effects of oxidative stress and increase interleukin 1 (IL1) and tumor necrosis factor alpha (TNF α) expression also induce pathological lesion in the testes characterized by absence of leydig cells and necrotic of immature spermatid with central clamping of necrotic spermatogonia, disorganized irregular seminiferous tubules with subscapular dilation and congestion, in epididymis tissue the most histopathological section showed widening of intertubular distance with evidence of sperm stasis and moderate cellular infiltration in peritubular tissue, focal hyperplasia of epididymal lining with blood vessels congestion and sever mononuclear cells infiltration in the vascular connective tissue, Fibrovascular tissue with newly form capillaries between epididymal tubules. Therefore, it is best to avoid eating fish species that contain tetrodotoxin in order to reduce the risks to one's health.

ACKNOWLEDGEMENTS

The authors are thankful to the head College of Veterinary Medicine, University of Baghdad for their assistance during work.

NOVELTY STATEMENT

insufficient knowledge on tetrodotoxin from current veterinary studies, hence the current study attempted to identify potential pathological effects in albino male rats repeatedly exposed to tetrodotoxin

AUTHORS CONTRIBUTION

these authors each contributed equally

CONFLICT OF INTEREST

The authors have declared no conflict of interest.

REFERENCES

- Abd ST, Gathwan, KH (2022). Protective Effect of Garlic on Pesticide (Cypermethrin) Induced Hepatotoxicity on Liver of Mice. *ACE J. Anim. Vet. Sci.*, 1(1): 1-3.
- Ahmed HA, Ali HA, Mutar, TF (2021). Protective effects of olive leaf extract against reproductive toxicity of the lead acetate in rats. *Environ. Sci. Pollut. Res.*, 28(44): 63102-63110. <http://doi.org/10.1007/s11356-021-15240-3>

- Al-Ghurabi, BH (2013). Impact of smoking on the IL-1 [Beta], IL-8, IL-10, IL-17 and TNF-[alpha] production in chronic periodontitis patients. *J. Asian Sci. Res.*, 3(5): 462-470.
- Alhatali B, Al Lawatia S, Khamis, F, Kantur S, Al-Abri S, KapilV, Thomas J (2022). A cluster of tetrodotoxin poisoning in Oman. *Clin. Toxicol.*, 60(2): 262-266. <http://doi.org/10.1080/15563650.2021.1917595>
- AL-Okaily BN, Ahmed JN (2015). Role of alcoholic extract of Rocket (*Eruca sativa*) leaves on male reproduction of experimentally induced-oxidative stressed rats. *The Iraqi Journal of Veterinary Medicine*, 39(2): 47-54. <https://doi.org/10.30539/iraqijvm.v39i2.177>
- Al-Sabaawy HB, Al-Kaisie BI (2021). Effects of Sub Lethal Concentrations of Sodium Fluoride on Sperm Activity and on the level of Sex Hormones of Adult Male Albino Rats. *The Iraqi Journal of Veterinary Medicine*, 44(2): 92-98. <https://doi.org/10.30539/ijvm.v44i2.980>.
- AL-Samarrae IAA, AL -Maadhidi RNA (2018). Evaluation of interleukins (2, 6 and 8) in immunized white rats by *Salmonella enterica* subspecies typhimurium and *Cryptococcus neoformans* antigens. *The Iraqi Journal of Veterinary Medicine*, 41(2): 72-6. <https://doi.org/10.30539/iraqijvm.v41i2.51>
- Asadi N, Bahmani M, Kheradmand A, Kopaei M R (2017). The impact of oxidative stress on testicular function and the role of antioxidants in improving it. *J. Clin. Diagnost. Res.*, Vol-11(5): IE01-IE05. <http://doi.org/10.7860/JCDR/2017/23927.9886>
- Bennetts L E, Aitken R J (2005). A comparative study of oxidative DNA damage in mammalian spermatozoa. *Mol. Reprod.*, 71:77-87. <http://doi.org/10.1002/mrd.20285>
- Bertheloot D, Latz E (2017). HMGB1, IL-1 α , IL-33 and S100 Proteins: Dual Function Alarmins. *Cell Mol. Immunol.*, 14:43-64. <http://doi.org/10.1038/cmi.2016.34>
- Boraschi D (2022). What Is IL-1 for? The Functions of Interleukin-1 Across Evolution. *Front. Immunol.*, 13: 872155. <http://doi.org/10.3389/fimmu.2022.872155>
- Bradley J R (2008). TNF-Mediated inflammatory disease. *J. Pathol.*, 214: 149-160. <http://doi.org/10.1002/path.2287>
- Bucciarelli G M, Lechner, M, Fontes A, Kats L B, Eisthen H L, Shaffer H B (2021). From poison to promise: The evolution of tetrodotoxin and its potential as a therapeutic. *Toxins*, 13: 517. <http://doi.org/10.3390/toxins13080517>
- Dinarello CA (2006). Interleukin 1 and interleukin 18 as mediators of inflammation and the aging process. *Am J. Clin. Nutr.*, 83:447S-455S. <http://doi.org/10.1093/ajcn/83.2.447S>
- Dinarello CA (2009). Immunological and inflammatory functions of the interleukin-1 family. *Annu. Rev. Immunol.*, 27:519-550. <http://doi.org/10.1146/annurev.immunol.021908.132612>
- Dinarello CA, Simon A, van der Meer JWM (2012). Treating Inflammation by Blocking Interleukin-1 in a Broad Spectrum of Diseases. *Nat. Rev. Drug Discover.*, 11:633-52. <http://doi.org/10.1038/nrd3800>
- Ding WX, Shen HM, Zhu HG, Ong CN (1998). Studies on oxidative damage induced by cyanobacteria extract in primary cultured rat hepatocytes. *Environ. Res.*, 78(1):12-8. <http://doi.org/10.1006/enrs.1998.3843>
- Fabisiak JP, Borisenko GG, Liu SX, Tyurin VA, Pitt BR and Kagan VE (2002). Redox sensor function of metallothioneins. *J. Methods Enzymol.*, 353: 268-81. [http://doi.org/10.1016/s0076-6879\(02\)53055-x](http://doi.org/10.1016/s0076-6879(02)53055-x)

- Gehring MM, Shephard EG, Downing TG, Wiegand C, Neilan BA (2004). An investigation into the detoxification of microcystin-LR by the glutathione pathway in Balb/c mice. *Int J Biochem Cell Biol.*, 36(5):931-41. <http://doi.org/10.1016/j.biocel.2003.10.012>
- Han Y, Yu Y, Liang C, Shi Y, Zhu Y Zheng H *et al.*, (2019). Fluoride- induced unrestored arrest during haploid period of spermatogenesis via the regulation of DDX25 in rats. *Environ. Pollut.*, 253:538-551. <http://doi.org/10.1016/j.envpol.2019.06.107>
- Hassoun A E R, Ujević I, Jemaa S, Roje-Busatto R, Mahfouz C, Fakhri M *et al.*, (2022). Concentrations of Tetrodotoxin (TTX) and Its Analogue 4,9-Anhydro TTX in Different Tissues of the Silver-Cheeked Pufferfish (*Lagocephalus scleratus*, Gmelin, 1789) Caught in the South-Eastern Mediterranean Sea, Lebanon. *Toxins*, 14: 123. <http://doi.org/10.3390/toxins14020123>
- He X, Wu H, Ye Y, Gong X, Bao B (2022). Transcriptome analysis revealed gene expression feminization of testis after exogenous tetrodotoxin administration in pufferfish. *Takifugu flavidus*. *BMC Genom.*, 23:553 <https://doi.org/10.1186/s12864-022-08787-z>
- Horiuchi T, Mitoma H, Harashima, S, Tsukamoto H, Shimoda T. (2010). Transmembrane TNF- α : Structure, function and interaction with anti-TNF agents. *Rheumatology.*, 49: 1215–1228. <http://doi.org/10.1093/rheumatology/keq031>
- Humadai T, AL-Kaisei B (2023). Toxicopathological Effects of Tetrodotoxin In Brain of Male Albino Rats. *Iraqi J. Vet. Med.*, under press.
- Ito E, Satake M, Ofuji K, Kurita N, McMahon T, James K (2000). Multiple organ damage caused by a new toxin azaspiracid, isolated from mussels produced in Ireland. *Toxicon*, 38(7):917-30. [http://doi.org/10.1016/s0041-0101\(99\)00203-2](http://doi.org/10.1016/s0041-0101(99)00203-2)
- Jang D I, Lee A H, Shin H Y, Song H.R, Park J H, Kang T B, *et al.*, (2021). The Role of Tumor Necrosis Factor Alpha (TNF α) in Autoimmune Disease and Current TNF α Inhibitors in Therapeutics. *Int. J. Mol. Sci.*, 22: 2719. <https://doi.org/10.3390/ijms22052719>
- Kaneko N, Kurata M, Yamamoto T, Morikawa S, Masumoto J (2019). The role of interleukin-1 in general pathology. *Inflamm. Regenerat.*, 39:12 <http://doi.org/10.1186/s41232-019-0101-5>
- Kang YJ (2006). Metallothionein redox cycle and function. *Experimental Biology and Medicine* (Maywood), 231:1459–67. <http://doi.org/10.1177/153537020623100903>
- Laura J, Niedernhofer J, Scott D, Carol A, Rouzer RE (2003). Malondialdehyde, a Product of Lipid Peroxidation, Is Mutagenic in Human Cells. *J. Biolog. Chem.*, 278(33): 31426–31433. <http://doi.org/10.1074/jbc.M212549200>
- Lysiak JJ (2004). The role of tumor necrosis factor- α and interleukin-1 in the mammalian testis and their involvement in testicular torsion and autoimmune orchitis. *Reprod. Biol. Endocrinol.*, 2(1):1-10. <http://www.rbj.com/content/2/1/9>
- Neamah, GAK, Yousif EH (2022). Determination of Depleted Uranium Concentration and Histopathological Changes in Local Iraqi Fish and Chickens. *Iraqi J. Vet. Med.*, 43(2): 86–97. <https://doi.org/10.30539/iraqijvm.v43i2.537>
- Özogul F, Hamed I (2018). Marine-Based Toxins and Their Health Risk. chapter three. Copyright © Elsevier Inc. <http://dx.doi.org/10.1016/B978-0-12-811442-1.00003-1>
- Pinho GL, da Rosa CM, Maciel FE, Bianchini A, Yunes JS, Proenca LA (2005). Antioxidant responses and oxidative stress after microcystin exposure in the hepatopancreas of an estuarine crab species. *Ecotoxicol. Environ. Saf.*, 61(3):353–60. <http://doi.org/10.1016/j.ecoenv.2004.11.014>
- Robaire B, Hinton BT (2006). Orgebin-Crist, The Epididymis. In Knobil and Neill's Physiology of Reproduction, 3rd ed.; Academic Press: St. Louis, MO, USA, 1071–1148.
- Said TM, Agarwal A, Sharma RK, Thomas AJ Jr, Sikka SC (2005). Impact of sperm morphology on DNA damage caused by oxidative stress induced by beta- nicotinamide adenine di nucleotide phosphate. *Fertil. Steril.*, 83(1):95–103. <http://doi.org/10.1016/j.fertnstert.2004.06.056>
- Saleh RA, Agarwal A (2002). Oxidative stress and male infertility: from research bench to clinical practice. *J. Androl.*, 23(6):737–52.
- Saoudi M, Messarah M, Boumendjel A, Abdelmouleh A, Kammoun W, Jamoussi K (2011). Extracted tetrodotoxin from puffer fish *Lagocephalus lagocephalus* induced hepatotoxicity and nephrotoxicity to Wistar rats. *African J. Biotechnol.*, 10(41): 8140-8145, 3. <http://doi.org/10.5897/AJB10.2531>
- SAS.2010.SAS/STAT Users Guide for Personal Computer. Release 9.13.SAS Institute, Inc., Cary, N.C., USA.
- Sullivan R, Frenette G, Girouard J (2007). Epididymosomes are involved in the acquisition of new sperm proteins during epididymal transit. *Asian J. Androl.*, 9: 483–491. <http://doi.org/10.1111/j.1745-7262.2007.00281.x>
- Suzuki M, Bartlett JD (2014). Sirtuin 1 and autophagy protect cells from fluoride-induced cell stress. *Biochimica et Biophysica Acta(BBA)-molecular basis of Disease*, 1842(2): 242-255. <http://doi.org/10.1016/j.bbadis.2013.11.023>
- Vinagre TM, Alciati JC, Regoli F, Bocchetti R, Yunes JS, Bianchini A (2003). Effect of microcystin on ion regulation and antioxidant system in gills of the estuarine crab *Chasmagnathus granulatus* (Decapoda, Grapsidae). *Comp Biochem Physiol. C Toxicol. Pharmacol.*, 135(1):67-75. [http://doi.org/10.1016/s1532-0456\(03\)00076-0](http://doi.org/10.1016/s1532-0456(03)00076-0)
- Wu P Y, Scarlata E, O'Flaherty C (2020). Long-Term Adverse Effects of Oxidative Stress on Rat Epididymis and Spermatozoa. *Antioxidants.*, 9: 170. <http://doi.org/10.3390/antiox9020170>
- Xie SW Li GT, Qu LJ, CaoY, Wang Q, Zhou JY (2016). Identification of new epididymal luminal fluid proteins involved in sperm maturation in infertile rats treated by dutasteride using iTRAQ. *Molecules.*, 21(5): 602. <http://doi.org/10.3390/molecules21050602>
- Yamagishi S I, Adachi H, Matsui T, Nakamura K, Enomoto M, Fukami A (2009). Decreased High-Density Lipoprotein Cholesterol Level is an Independent Correlate of Circulating Tumor Necrosis Factor- α in a General Population. *J. Adv. Treatment Cardiovascul. Dis.*, 32(9): E29-E32., <http://doi.org/10.1002/clc.20517>
- Yang G, Shao GF (2016). Elevated serum IL-11, TNF α , and VEGF expressions contribute to the pathophysiology of hypertensive intracerebral hemorrhage (HICH). *Neurol. Sci.*, 37: 1253–1259, <https://doi.org/10.1007/s10072-016-2576-z>
- Yar HS, Ismail DK, Alhmed MN (2012). Hepatoprotective effect of *Carthamus tinctorius* L. against carbon tetrachloride induced hepatotoxicity in rats. *Pharmacie Globale*, 3(9): 1.
- Yavasoglu MA, Karaaslan A, Uyanikgil Y, Sayim F, Ates U, Yavasoglu NUK (2008). Toxic effects of anatoxin-a on testes and sperm counts of male mice. *Exp. Toxicol. Pathol.*, <http://doi.org/10.1016/j.etp.2008.04.001>

- Zegura B, Sedmak B, Filipic M (2003). Microcystin-LR induces oxidative DNA damage in human hepatoma cell line HepG2. *Toxicon*, 41(1):41-8. [http://doi.org/10.1016/s0041-0101\(02\)00207-6](http://doi.org/10.1016/s0041-0101(02)00207-6)
- Zelová H, Hošek J (2013). TNF-alpha signalling and inflammation: interactions between old acquaintances. *Inflamm. Res.*, 62: 641–651. <https://doi.org/10.1007/s00011-013-0633-0>
- Zenclussen AC, Blois S, Stumpo R (2003). Murine absorption

- is associated with enhanced interleukin -6 level at the foeto-maternal interface cytokine. *Radiat. Res.*, 24(4):50-60. <http://doi.org/10.1016/j.cyto.2003.08.002>
- Zhang H, Park Y, Wu J, Chen XP, Lee S, Yang J (2009). Role of TNF- α in vascular dysfunction. *Clin. Sci.* 1;116(3):219-30. <https://doi.org/10.1042/cs20080196>
- Zimmer T (2010). Effects of tetrodotoxin on the mammalian cardiovascular system. *Mar. Drugs.*, 8: 741–762. <http://doi.org/10.3390/md8030741>