

Effect of *Acacia nilotica* Against Nephrotoxicity Induced by Gentamicin in Rat: Role of Antioxidants, Anti-Inflammatory and Antiapoptotic Markers

Saed A. Althobaiti¹, Safa H. Qahl², Layaly Elsigar¹, Lobna M.A. Gurafi¹, Zeinab Kanani¹, Mohamed Mohamed Soliman^{3*} and Omaira Nasir¹

¹Department of Biology, Turabah University College, Taif University, P.O. Box 11099, Taif, Saudi Arabia.

²Department of Biology, College of Science, University of Jeddah, Saudi Arabia, P.O. Box. 80327, Jeddah 21589

³Clinical Laboratories Sciences Department, Turabah University College, Taif University, P.O. Box 11099, Taif, Saudi Arabia

ABSTRACT

The generation of reactive oxygen species appears to be responsible for gentamicin nephrotoxicity. Recent research has shown that *Acacia nilotica* extract (AN) retains antioxidant and anti-inflammatory activity. This study assessed AN's inhibitory impact on rat nephrotoxicity induced by gentamicin. Twenty-four male Wister rats have sub-divided into 4 groups, the control one received saline; the second group was administered with AN extraction (5%) for fifteen days; group-3 rats were daily injected intraperitoneally with gentamicin (100 mg/kg) for fifteen days, and groups 4 include rats injected with gentamicin and with AN extraction (5%) for fifteen days as stated in groups 2 and 3. An identical normal saline volume was administered to control and gentamycin-treated rats. Serum was extracted for chemistry analysis. The tissue samples were taken for both histopathological and immunohistochemistry studies and the renal gene expression. Gentamicin significantly increased serum creatinine, urea, and uric acid. It decreased the levels SOD, catalase and GSH, with significant increases of the malondialdehyde (MDA). Co-treatment of gentamicin and AN significantly improved the aforementioned parameters through increased considerably antioxidant activity as well as up-regulation in the expression of HO-1 and Nrf2. Moreover, it showed antiapoptotic activity and down-regulation of the cox2, NF-kB, and TGF- β expression that induced by the gentamycin. Co-treatment of gentamicin and AN normalized renal injuries induced by the gentamycin administration at cellular levels. AN treatment induced ameliorative impacts against gentamycin induced nephrotoxicity at the histological, biochemical indices and the molecular levels.

Article Information

Received 23 May 2023

Revised 05 June 2023

Accepted 27 June 2023

Available online 30 October 2023
(early access)

Published 19 February 2025

Authors' Contribution

SAE, SHQ and LE conceived the idea and conducted the experiments. LMAG, ZK and ON analysed the data. SAE and SHQ wrote the manuscript. MMS readproof and submitted the manuscript.

Key words

Gentamicin, Nephrotoxicity, *Acacia nilotica*, Antioxidants, Anti-inflammatory, Anti-apoptotic, Gene expression

INTRODUCTION

A common aminoglycoside antibiotic, gentamicin (GM), is reserved for the most severe infections. Nonetheless, the emergence of nephrotoxicity severely restricts its application. Estimates suggest that after receiving the antibiotic, as many as 30% of patients may

develop renal impairment (Ali, 1995). Numerous studies have found multiple pathways involved in gentamicin-induced nephrotoxicity; such as ROS and reactive nitrogen species, antioxidants suppression, inflammatory processes activation, and the reduction of renal blood flow, all of which result in tubular necrosis, leukocyte infiltration, and cellular damage (Lopez-Novoa *et al.*, 2011). Tumor necrosis factor alpha and intercellular adhesion molecule-1 are up-regulated in gentamicin-induced nephrotoxicity (ICAM-1) (Geleilete *et al.*, 2002). Antioxidants and anti-inflammatory biomarkers have been shown to mitigate and counteract gentamicin induced kidney damage (Lopez-Novoa *et al.*, 2011). Herbal remedies were widely used to cure several medical conditions across the globe. About 1300 species can be found in the *Acacia* genus (Seigler, 2003), widespread in the warmest latitudes and, to a lesser extent, the tropics. The Fabaceae tree *A. nilotica*

* Corresponding author: mmsoliman@tu.edu.sa
0030-9923/2025/0002-0681 \$ 9.00/00



Copyright 2025 by the authors. Licensee Zoological Society of Pakistan.

This article is an open access article distributed under the terms and conditions of the Creative Commons Attribution (CC BY) license (<https://creativecommons.org/licenses/by/4.0/>).

has several medical applications and is widely used to treat many conditions, including the common bronchitis, cold, dysentery, diarrhea, biliousness, and leukoderma (Ambasta, 1986). Traditional practitioners employ it to combat specific skin, mouth and bone forms. The bark and or gum can be used to treat cancers ear, eye, and testicles. The root, wood and leaves are used for tuberculosis, smallpox, and ulcers treatment, respectively (Kalaivani and Mathew, 2010). In addition to its antispasmodic and anti-hypertensive properties, *A. nilotica* has been linked to a wide range of other biological activities (Gilani *et al.*, 1999), antidiabetic (Ahmad *et al.*, 2008), hypocholesterolemic (Maciejewski *et al.*, 2001) and lowered diabetes-related liver failure risk (Ahmad *et al.*, 2008). The current study was outlined to check the effect of AN extract against nephrotoxicity induced by gentamicin in rats at renal levels.

MATERIALS AND METHODS

Animals

A total of 24 Wistar male rats (150-155 g) were used. Animals were maintained and gained free food. Experiments done here were carried out following the guidelines of NIH and rules stated by Taif University, Saudi Arabia. Animals were handled for fifteen days before the onset of experiments.

Experimental protocol

Rats were received and allocated randomly into four groups. Group 1, rats received normal saline for fifteen days (control), Group 2 rats were treated with *Acacia nilotica* (AN) extraction (5%) for 15 days, Group 3, rats received gentamicin (100 mg/kg) intraperitoneally for consecutive 15 days. Group 4 injected by gentamicin in a dose of 100 mg/kg intraperitoneally and AN extract (5%) for consecutive fifteen days. An identical normal saline volume was administered to control and gentamycin-treated rats.

Sampling

After 15 days, animals were decapitated after euthanization. Blood were taken from the retro-orbital venous plexuses. After clotting, blood was centrifuged at 1000 xg for 15 min to extract serum, then kept at -30°C for future chemistry measurements. One kidney was removed from each rat, homogenized in PBS (cold). Next, centrifugation for 8 min at 2000 xp and 5°C for homogenate was done. The supernatant was kept at -20°C. The remaining part of kidney tissue was divided into 2 portions. Initial part was impeded in 10% formalin for histological and immunohistochemistry investigation

(Luna, 1968), and the other part was soaked in TRIZOL reagent and kept at -70°C for future gene expression.

Biochemical assay

Biomed Diagnostics (Egypt) reagent kits were used to measure serum uric acid, urea, and creatinine levels. Superoxide dismutase (SOD) activity, reduced glutathione (GSH), catalase and malondialdehyde (MDA) were assessed following the protocols provided by the reagent kits acquired from Biodiagnostic (Egypt).

Histological and immunohistopathological screening

Kidney samples were soaked in 10% neutral formaldehyde buffer solution (Sigma-Aldrich) for in a 24 h. Tissues were fixed by a paraffin integration device (Bancroft and Layton, 2012). Immunohistological examination of the kidney was down as explained elsewhere (Malkiewicz *et al.*, 2006). After drying kidney tissues, they were emersed in paraffin wax. Five small parts of kidney were cut, then mounted, and then incubated for 12 h. The sections were blocked for 30 min then incubated with diluted (1:1500) polyclonal anti- TGF- β , NF-kB, and COX-2 antibodies at 4° C for 12 h. Sections have rinsed by PBS 3 times then incubated with 2nd antibody (biotinylated anti-rabbit IgG, 1:500). Finally incubated with avidin-biotin-peroxidase for 30 min at room temperature. Samples were counterstained with hematoxylin. DAB was used to visualize the peroxidase reaction.

Gene expression-analysis (qRT-PCR)

To study gene expression in the kidney, RT-PCR was used. Various renal genes were discovered using RT-PCR. Fifty mg of renal tissue were soaked in TRIZOL reagent (Invitrogen, CA, USA) to get the total RNA. RNA concentrations were measured and RNA of ratio 1.8 was used for cDNA synthesis using the synthesis of cDNA. SYBR stain mix and primers written down in Table I were used to amplify cDNA using quantitative RT-PCR. The total reaction volume is 20 μ l, which consists of 10 μ l of SYBR Mix, 0.5 μ l of each forward and reverse primer, and 9 μ l of DNA template of each sample. The quantitative RT-PCR amplification began with 10 min of reverse transcription at 55°C. The cDNAs were amplified using 41 cycles, each consists of denaturation at 94°C for 6 sec, annealing at 55-57°C for 25 sec, and extension at 72°C for 10 sec.

During the extension process, data was collected. Analysis for curve (melting) was done to confirm specificity and authenticity of PCR products. Results were gathered using Rotor-Gene-Q (Qiagen, USA), which assessed the threshold cycle value (Ct). The amplification data was analyzed using two methodological approaches (Livak and Schmittgen, 2001).

Table I. Primers used for RT-PCR.

Gene name	Primer sequence 5' → 3'	Direction	Accession number
CASP3	CTGGACTGCGGTATTGAGAC	Sense	NM_012922.2
	CCGGGTGCGGTAGAGTAAGC	Antisense	
Bax	GCGAATTGGCGATGAACTG	Sense	NM_017059.2
	ATGGTTCTGATCAGCTCGGG	Antisense	
Nrf2	TGTCAGCTACTCCAGGTTG	Sense	NM_031789.2
	ATCAGGGGTGGTGAAGACTG	Antisense	
HO-1	AGGATTAAGTGAAGGCGAGCAT	Sense	NM_017050.1
	TCTACAGTTAGCAGGCCAGCAG	Antisense	
Bcl-2	GATTGTGGCCTTCTTTGAGT	Sense	NM_016993.1
	ATAGTTCCACAAAGGCATCC	Antisense	
GAPDH	TCAAGAAGGTGGTGAAGCAG	Sense	NM_017008.4
	AGGTGGAAGAATGGGAGTTG	Antisense	

Statistical analysis

Data explained as means $\pm$ SEM. The analysis of data was achieved using GraphPad Prism 5 program. Data was analyzed using One-way ANOVA. Tukey-Kramer post-analysis test was used to examine the means. The significance level was established at $P < 0.05$.

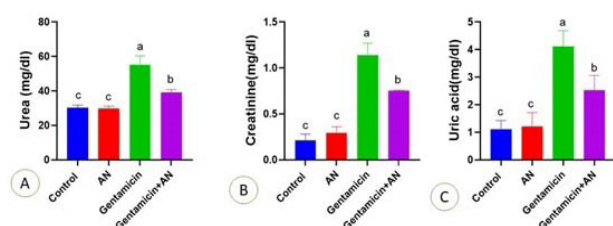

Fig. 1. Effect of *Acacia nilotica* (AN) supplementation on the level of Urea (A), creatinine (B) and serum Uric acid (C) of gentamycin treated rats. Values are represented as Mean $\pm$ SEM. The column mean values with different letters superscripts were significantly (a, b, c, d) ($P < 0.05$) different.

RESULTS

AN restores the biochemical and antioxidant markers in nephrotoxicity induced by gentamycin in rats

Our results showed that there were a significant elevation in renal biomarkers (uric acid, urea, and creatinine) in gentamycin-treated rats concerning the other treated rats. In addition, there were a substantial decreases in renal biomarkers levels in the AN co-treated with gentamycin treated rats concerning the gentamycin treated rats (Fig. 1). Significant decreases in the CAT, SOD, and GSH activities were accompanied by notable elevation

in the levels of MDA in the gentamycin-treated rats. Conversely, AN co-treated with gentamycin-treated rats showed significant increases in the CAT, SOD, and GSH activities accompanied with prominent decline in the levels of MDA concerning the gentamycin injected rats (Fig. 2).

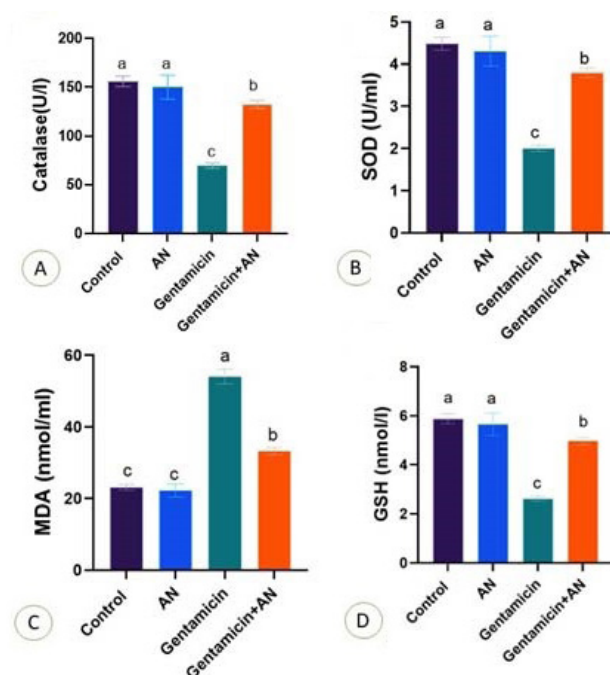

Fig. 2. Effect of *Acacia nilotica* (AN) supplementation on the level of catalase (A), SOD (B), serum MDA (C) and GSH (D) of gentamycin treated rats. Values are represented as Mean $\pm$ SEM. The column mean values with different letters superscripts (a, b, c, d) were significantly ($P < 0.05$) different.

Effect of AN on the apoptosis and oxidative stress marked genes

Figure 3 shows significant downregulation of the HO-1, Nrf2, and Bcl2 expression with substantial upregulation of caspase-3 mRNA expression the gentamicin-treated rats compared with other groups. Otherwise, AN treated gentamicin group showed significant HO-1, Nrf2, and Bcl2 mRNA expression normalization accompanied by a marked down-regulation of the caspase-3-mRNA expression concerning the gentamicin-treated rats.

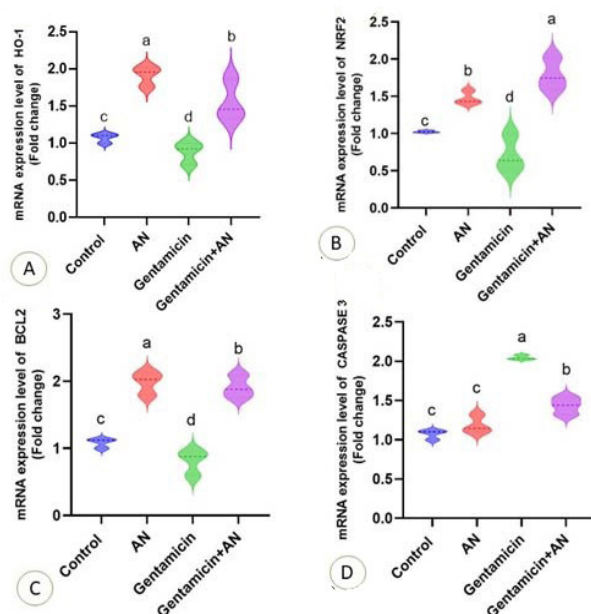

Fig. 3. Effect of *Acacia nilotica* (AN) supplementation on the level mRNA expression of HO-1 (A), Nrf2 (B), Bcl-2 (C) and Caspase-3 (D) of gentamicin treated rats. Values are represented as Mean $\pm$ SEM. The column mean values with different letters (a, b, c, d) superscripts were significantly $P < 0.05$ different.

Effect of AN on renal histopathology and immunohistochemistry and renal COX-2, NF- κ B, and TGF- β expression

Figure 4 shows that the control group, and the AN group show intact renal corpuscles with normal glomeruli of renal parenchyma and normal proximal (PT) and distal convoluted tubules. The gentamicin-treated rats showed shrinkage of glomeruli with severe glomerular congestion and inflammatory cell infiltration. The gentamicin + AN treated group showed intact glomeruli with mild to moderate congestion in glomerular blood vessels in addition to sloughing of tubular epithelium. The COX-2 expression was mild in the control group and had an adverse expression in the control group showing weak expression

of inflammatory markers (COX-2, NF- κ B, TGF- β) in renal tubules. AN treated group showed negative immune reaction for COX-2, NF- κ B and TGF- β in gentamicin treated group showing a significant increase of COX-2, NF- κ B, and TGF- β positive renal tubular epithelium kidney of gentamicin+AN treated group showing a marked decrease in COX2, NF- κ B positive renal tubular epithelium (Figs. 5, 6 and 7).

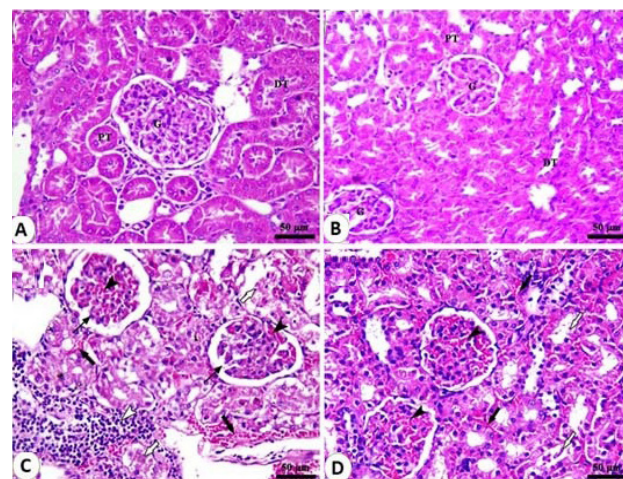

Fig. 4. Histological structure of renal parenchyma of rats: A, control group showing intact renal corpuscles with glomeruli (G) surrounded with capsular space (G) in addition to normal proximal (PT) and distal convoluted tubules (DT). B, renal cortex of *Acacia nilotica* (AN) group showing normal renal corpuscles with glomeruli (G) surrounded with capsular space in addition to normal proximal (PT) and distal convoluted tubules (DT). C, renal cortex of gentamicin treated group showing shrinkage of glomeruli (thin black arrows) with severe congestion in glomeruli (black arrowheads) and interstitial blood vessels (thick black arrows) in addition to infiltration with inflammatory cells (white arrowheads) and tubular necrosis (white arrows). D, renal cortex of gentamicin + AN treated group showing intact glomeruli with mild to moderate congestion in glomerular blood vessels (black arrowheads) and interstitial blood vessels (black arrows) in addition to sloughing of tubular epithelium and presence of cellular debris in the lumen of some tubules (white arrows). Stain H and E, Bar = 50 μ m.

DISCUSSION

Even though gentamicin can cause kidney damage, it is still the best antibiotic for treating bacteria immune to other antibiotics. Acute kidney failure has been extensively studied in experimental settings using gentamicin-induced nephrotoxicity as an animal model (Farombi and Ekor, 2006). As known, oxidative stress markers can control

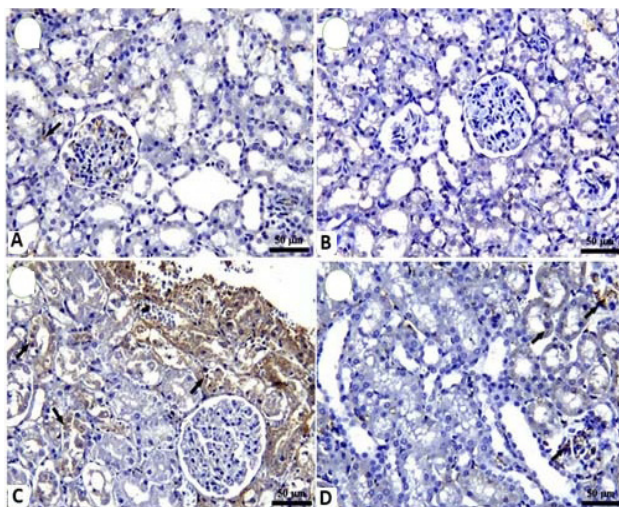

Fig. 5. Histological structure of rat kidney: **A**, control group showing weak expression of COX-2 in renal tubules (arrow). **B**, AN treated group showing negative expression of COX-2. **C**, gentamicin treated group showing a significant increase of COX2 positive renal tubular epithelium (arrows). **D**, gentamicin + AN treated group showed a marked decrease in COX2-positive renal tubular epithelium (arrows). COX-2 IHC, Bar= 50.

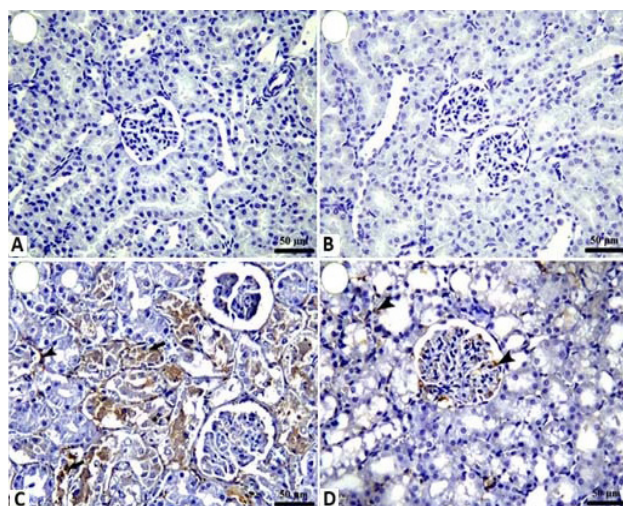

Fig. 6. Histological structure of rat kidney: **A**, control group showing negative expression of NF-κB. **B**, AN treated group showing negative expression of NF-κB. **C**, gentamicin treated group showing a significant increase of NF-κB positive tubular epithelium (arrows) and interstitial cells (arrowhead). **D**, gentamicin+AN treated group showing marked negative expression of NF-κB in renal tubules with few positive interstitial cells and glomerular interstitial tissue (arrowheads). NF-κB IHC, Bar= 50.

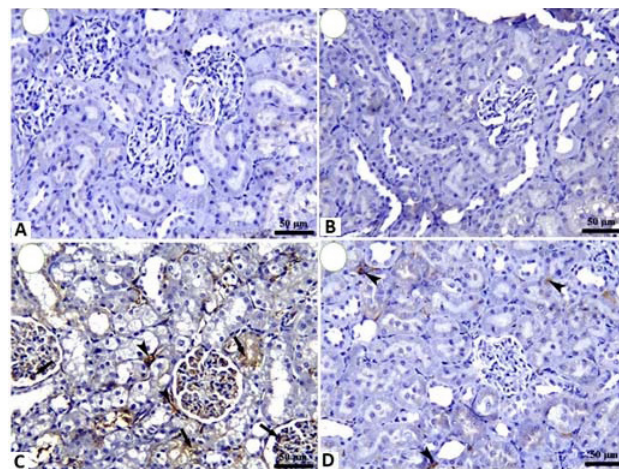

Fig. 7. Histological structure of rat kidney: **A**, control group showing negative expression of TGF-β. **B**, AN treated group showing negative expression of TGF-β. **C**, gentamicin treated group showing a significant increase of TGF-β positive tubular epithelium and glomerular interstitial tissue (arrows) in addition to interstitial tissue (arrowheads). **D**, gentamicin+AN treated group showing a marked decrease in TGF-β positive interstitial tissue of renal cortex (arrowheads). TGF-β IHC, Bar= 50.

pathogenesis of nephrotoxicity induced by gentamicin. ROS is the major mediator in the incidence of tubular and glomerular necrosis. Initiation of the inflammatory process is greatly aided by reactive oxygen species, which do so by activating nuclear factor kappa B (Lopez-Novoa *et al.*, 2011). One could argue that oxidative-stress and organs inflammation are the sensors of pathogenesis of nephrotoxicity induced by gentamicin, creating a feedback loop that amplifies damage and linking the mechanisms responsible for tubular and glomerular alterations (Lopez-Novoa *et al.*, 2011).

In nephrotoxicity induced by gentamicin, marked increases in creatinine and urea levels indicated a significant impairment in kidney function (Kalayarasan *et al.*, 2009). At first in renal diseases, the blood creatinine level, is the most powerful indicator compared to urea. Urea concentrations rise further after parenchymal injury (Gilbert *et al.*, 1989). Blood creatinine, BUN, MDA and uric acid, all are increased significantly after gentamicin administration, as has been previously reported (Nitha and Janardhanan 2008; Khan *et al.*, 2009).

Increased malondialdehyde levels are characteristic of nephrotoxicity induced by gentamicin due to high production of free radicals. When comparing gentamicin-only treated rats to those treated with AN and gentamicin, the latter group showed significantly less of an increase

in serum creatinine, urea, and malondialdehyde. Our data was in harmony with as they reported that the treatment with *A. nilotica* was more effective than glibenclamide at reducing elevated serum urea and creatinine levels. Consumption of AN improves glomerular function, as indicated by the decrease renal biomarkers and increased creatinine clearance.

Comparing gentamicin findings, we found a decline in glutathione content and activity of antioxidants, catalase, and SOD accompanied by notable increases in the MDA. Karahan *et al.* (2005) showed that gentamicin did not raise renal glutathione in comparison to the control group. Antioxidant enzymes could be rendered ineffective due to the elevated ROS production seen in gentamicin-induced nephrotoxicity (Farombi and Ekor, 2006). The concentration of measured antioxidants were markedly increased in AN group than in gentamicin injected rats, confirming the potential antioxidant effect of AN (Omara *et al.*, 2012), this action was returned to high contents tannins and polyphenols (Tsuneki *et al.*, 2004) and that show antioxidant impact (Kumar, 1983) in addition to its scavenging ability (Kalaivani and Mathew, 2010).

Oxidative stress can stimulates NFkB which is essential for inflammation, cell proliferation, and programmed cell death (Brasier, 2006). In this study, gentamicin treatment increased NF-κB, as indicated by the upregulation of NFkB immune-reactivity in the kidneys of the experimental animals. The expressions of COX-2 and TGF-1 also went up, which was associated with injury (Gao *et al.*, 2010). On the other way, the co-treatment of AN+Gentamycin showed to overcome the gentamycin action on the inflammatory cytokines. This result was consistent with (Omara *et al.*, 2013) in which they confirmed that *A. nilotica* declined cyclooxygenase-2 (COX-2) stimulation in CCl₄-treated rats. This effect was return to the biological activities of the AN such as anti-inflammatory due to its phenolic compounds

Apoptosis plays a key role in the initiation of inflammatory process through ROS induction. Generation of ROS activates different intrinsic and mitochondria-dependent pathways to induce apoptosis. In the present study, apoptosis induced by gentamicin occurred through the reduction in the expression of Bcl-XL and up-regulation of apoptosis associated markers as partly explained here and by others (Song *et al.*, 2014). The release of ROS can trigger apoptosis by way of an intrinsic, mitochondria-dependent pathway. Alteration in apoptosis and anti-apoptosis markers confirmed renal apoptosis induced by gentamicin. These results matched a recent study showing that gentamicin-induced renal damage was linked to the caspase-dependent apoptotic signaling pathway.

Of note, the antioxidant defensive mechanism is

regulated by Nrf2 which regulates HO-1 production and expression that stop damage of cells (Yu *et al.*, 2019). Substantial evidence suggests that targeting both Nrf2 and HO-1 expression may be protective against nephrotoxicity induced by gentamycin (Subramanian *et al.*, 2015; He *et al.*, 2015; Nassan *et al.*, 2021), this was supported by our finding concerning the stimulating effect of the AN on Nrf2 and HO-1 signaling pathways that were inhibited by gentamycin treatment, this effect was due to the antioxidant effect of the AN (Omara *et al.*, 2012).

CONCLUSION

In conclusion, *Acacia Nilotica* extraction ameliorated nephrotoxicity induced by the gentamycin administration through its antioxidant potential and stimulation of the HO-1, Nrf2, and its antiapoptotic activity in addition to its anti-inflammatory activity through modulation of the COX2, NF-κB, and TGF-β activities. It restored the altered histopathological changes induced by gentamycin. Therefore, we proposed for the first time the intracellular pathway of AN against gentamycin-induced nephrotoxicity.

ACKNOWLEDGMENT

We appreciate the continuous encouragement from Taif University, Taif, Saudi Arabia.

Funding

None.

IRB approval

Not applicable.

Ethical statement

The guidelines stated by National Institutes of Health for animal use were strictly followed in this investigation.

Data availability

Data of this paper is available upon request.

Statement of conflict of interest

The authors have declared no conflict of interest.

REFERENCES

- Ahmad, M., Zaman, F., Sharif, T. and Ch, M.Z., 2008. Antidiabetic and hypolipidemic effects of aqueous methanolic extract of *Acacia nilotica* pods in alloxan-induced diabetic rabbits. *Scand. J. Lab. Anim. Sci.*, **35**: 29.

- Ali, B.H., 1995. Gentamicin nephrotoxicity in humans and animals: Some recent research. *Gen. Pharmacol.*, **26**: 1477. [https://doi.org/10.1016/0306-3623\(95\)00049-6](https://doi.org/10.1016/0306-3623(95)00049-6)
- Ambasta, S.S., 1986. *The useful plants of India*. Publications and Information Directorate.
- Bancroft, J.D. and Layton, C., 2012. *The hematoxylin and eosin. Bancroft's theory and practice of histological techniques*, pp. 173. <https://doi.org/10.1016/B978-0-7020-4226-3.00010-X>
- Brasier, A.R., 2006. The NF- κ B regulatory network. *Cardiovasc. Toxicol.*, **6**: 111. <https://doi.org/10.1385/CT:6:2:111>
- Farombi, E. and Ekor, M., 2006. Curcumin attenuates gentamicin-induced renal oxidative damage in rats. *Fd. Chem. Toxicol.*, **44**: 1443. <https://doi.org/10.1016/j.fct.2006.05.005>
- Galaly, S., Ahmed, O. and Mahmoud, A., 2014. Thymoquinone and curcumin prevent gentamicin-induced liver injury by attenuating oxidative stress, inflammation and apoptosis. *J. Physiol. Pharmacol.*, **65**: 823.
- Gao, X., Picchi, A. and Zhang, C., 2010. Upregulation of TNF- α and receptors contribute to endothelial dysfunction in Zucker diabetic rats. *Am. J. Biomed. Sci.*, **2**: 1. <https://doi.org/10.5099/aj100100001>
- Geleilate, T.J., Melo, G.C., Costa, R.S., Volpini, R.A., Soares, T.J. and Coimbra, T.M., 2002. Role of myofibroblasts, macrophages, transforming growth factor- β endothelin, angiotensin-II, and fibronectin in the progression of tubulointerstitial nephritis induced by gentamicin. *J. Nephrol.*, **15**: 633.
- Gilani, A., Shaheen, F., Zaman, M., Janbaz, K., Shah, B. and Akhtar, M., 1999. Studies on antihypertensive and antispasmodic activities of methanol extract of *Acacia nilotica* pods. *Phytother. Res. Int. J. Dev. Pharmacol. Toxicol. Evaluat. Nat. Prod. Deriv.*, **13**: 665. [https://doi.org/10.1002/\(SICI\)1099-1573\(199912\)13:8<665::AID-PTR563>3.0.CO;2-T](https://doi.org/10.1002/(SICI)1099-1573(199912)13:8<665::AID-PTR563>3.0.CO;2-T)
- Gilbert, D., Wood, C., Kohlhepp, S., Kohnen, P., Houghton, D., Finkbeiner, H., Lindsley, J. and Bennett, W., 1989. Polyaspartic acid prevents experimental aminoglycoside nephrotoxicity. *J. Infect. Dis.*, **159**: 945. <https://doi.org/10.1093/infdis/159.5.945>
- He, L., Peng, X., Zhu, J., Liu, G., Chen, X., Tang, C., Liu, H., Liu, F. and Peng, Y., 2015. Protective effects of curcumin on acute gentamicin-induced nephrotoxicity in rats. *Can. J. Physiol. Pharmacol.*, **93**: 275. <https://doi.org/10.1139/cjpp-2014-0459>
- Kalaivani, T. and Mathew, L., 2010. Free radical scavenging activity from leaves of *Acacia nilotica* (L.) Wild. ex Delile, an Indian medicinal tree. *Fd. chem. Toxicol.*, **48**: 298. <https://doi.org/10.1016/j.fct.2009.10.013>
- Kalayarasan, S., Prabhu, P.N., Sriram, N., Manikandan, R., Arumugam, M. and Sudhandiran, G., 2009. Diallyl sulfide enhances antioxidants and inhibits inflammation through the activation of Nrf2 against gentamicin-induced nephrotoxicity in Wistar rats. *Eur. J. Pharmacol.*, **606**: 162. <https://doi.org/10.1016/j.ejphar.2008.12.055>
- Karahan, İ., Ateşşahin, A., Yılmaz, S., Çeribaşı, A. and Sakin, F., 2005. Protective effect of lycopene on gentamicin-induced oxidative stress and nephrotoxicity in rats. *Toxicology*, **215**: 198. <https://doi.org/10.1016/j.tox.2005.07.007>
- Khan, S.A., Priyamvada, S., Farooq, N., Khan, S., Khan, M.W. and Yusufi, A.N., 2009. Protective effect of green tea extract on gentamicin-induced nephrotoxicity and oxidative damage in rat kidney. *Pharmacol. Res.*, **59**: 254. <https://doi.org/10.1016/j.phrs.2008.12.009>
- Kumar, R., 1983. Chemical and biochemical nature of fodder tree leaf tannins. *J. Agric. Fd. Chem.*, **31**: 1364. <https://doi.org/10.1021/jf00120a055>
- Livak, K.J. and Schmittgen, T.D., 2001. Analysis of relative gene expression data using real-time quantitative PCR and the 2- $\Delta\Delta$ CT method. *Methods*, **25**: 402. <https://doi.org/10.1006/meth.2001.1262>
- Lopez-Novoa, J.M., Quiros, Y., Vicente, L., Morales, A.I. and Lopez-Hernandez, F.J., 2011. New insights into the mechanism of aminoglycoside nephrotoxicity: An integrative point of view. *Kidney Int.*, **79**: 33. <https://doi.org/10.1038/ki.2010.337>
- Luna, L.G., 1968. *Manual of histologic staining methods of the Armed Forces Institute of Pathology*.
- Maciejewski, R., Ruciński, P., Burski, K. and Figura, T., 2001. Changes in glucose, cholesterol and serum lipid fraction levels in experimental diabetes. In: *Annls Univ. Mar. Curie-Skłodowska. Sec. D: Med.*, pp. 363.
- Malkiewicz, K., Koterak, M., Folkesson, R., Brzezinski, J., Winblad, B., Szutowski, M. and Benedikz, E., 2006. Cypermethrin alters glial fibrillary acidic protein levels in the rat brain. *Environ. Toxicol. Pharmacol.*, **21**: 51. <https://doi.org/10.1016/j.etap.2005.06.005>
- Nassan, M.A., Soliman, M.M., Aldaharani, A., Althobaiti, F. and Alkhedaide, A.Q., 2021. Ameliorative impacts of *Glycyrrhiza glabra*

- root extract against nephrotoxicity induced by gentamicin in mice. *Fd. Sci. Nutr.*, **9**: 3405. <https://doi.org/10.1002/fsn3.2183>
- Nitha, B. and Janardhanan, K., 2008. Aqueous-ethanolic extract of morel mushroom mycelium *Morchella esculenta*, protects cisplatin and gentamicin induced nephrotoxicity in mice. *Fd. Chem. Toxicol.*, **46**: 3193. <https://doi.org/10.1016/j.fct.2008.07.007>
- Omara, E.A., Nada, S.A. and El-Toumy, S.A., 2013. Evaluation of hepatoprotective activity of the *Acacia nilotica* flowers on carbon tetrachloride-induced liver damage in rats. *Planta Med.*, **79**: PB36. <https://doi.org/10.1055/s-0033-1351981>
- Omara, E.A., Nada, S.A., Farrag, A.R.H., Sharaf, W.M. and El-Toumy, S.A., 2012. Therapeutic effect of *Acacia nilotica* pods extract on streptozotocin induced diabetic nephropathy in rat. *Phytomedicine*, **19**: 1059. <https://doi.org/10.1016/j.phymed.2012.07.006>
- Seigler, D.S., 2003. Phytochemistry of *Acacia* sensu lato. *Biochem. Syst. Ecol.*, **31**: 845. [https://doi.org/10.1016/S0305-1978\(03\)00082-6](https://doi.org/10.1016/S0305-1978(03)00082-6)
- Song, E., Fu, J., Xia, X., Su, C. and Song, Y., 2014. Bazhen decoction protects against acetaminophen induced acute liver injury by inhibiting oxidative stress, inflammation and apoptosis in mice. *PLoS One*, **9**: e107405. <https://doi.org/10.1371/journal.pone.0107405>
- Subramanian, P., Anandan, R., Jayapalan, J.J. and Hashim, O.H., 2015. Hesperidin protects gentamicin-induced nephrotoxicity via Nrf2/HO-1 signaling and inhibits inflammation mediated by NF- κ B in rats. *J. Funct. Fd.*, **13**: 89. <https://doi.org/10.1016/j.jff.2014.12.035>
- Tsuneki, H., Ishizuka, M., Terasawa, M., Wu, J.B., Sasaoka, T. and Kimura, I., 2004. Effect of green tea on blood glucose levels and serum proteomic patterns in diabetic (db/db) mice and on glucose metabolism in healthy humans. *BMC Pharmacol.*, **4**: 1. <https://doi.org/10.1186/1471-2210-4-18>
- Yu, H., Chen, B. and Ren, Q., 2019. Baicalin relieves hypoxia-aroused H9c2 cell apoptosis by activating Nrf2/HO-1-mediated HIF1 α /BNIP3 pathway. *Artif. Cells, Nanomed. Biotechnol.*, **47**: 3657. <https://doi.org/10.1080/21691401.2019.1657879>